Transition toward the pharynx: **oropharyngeal or faucial isthmus**



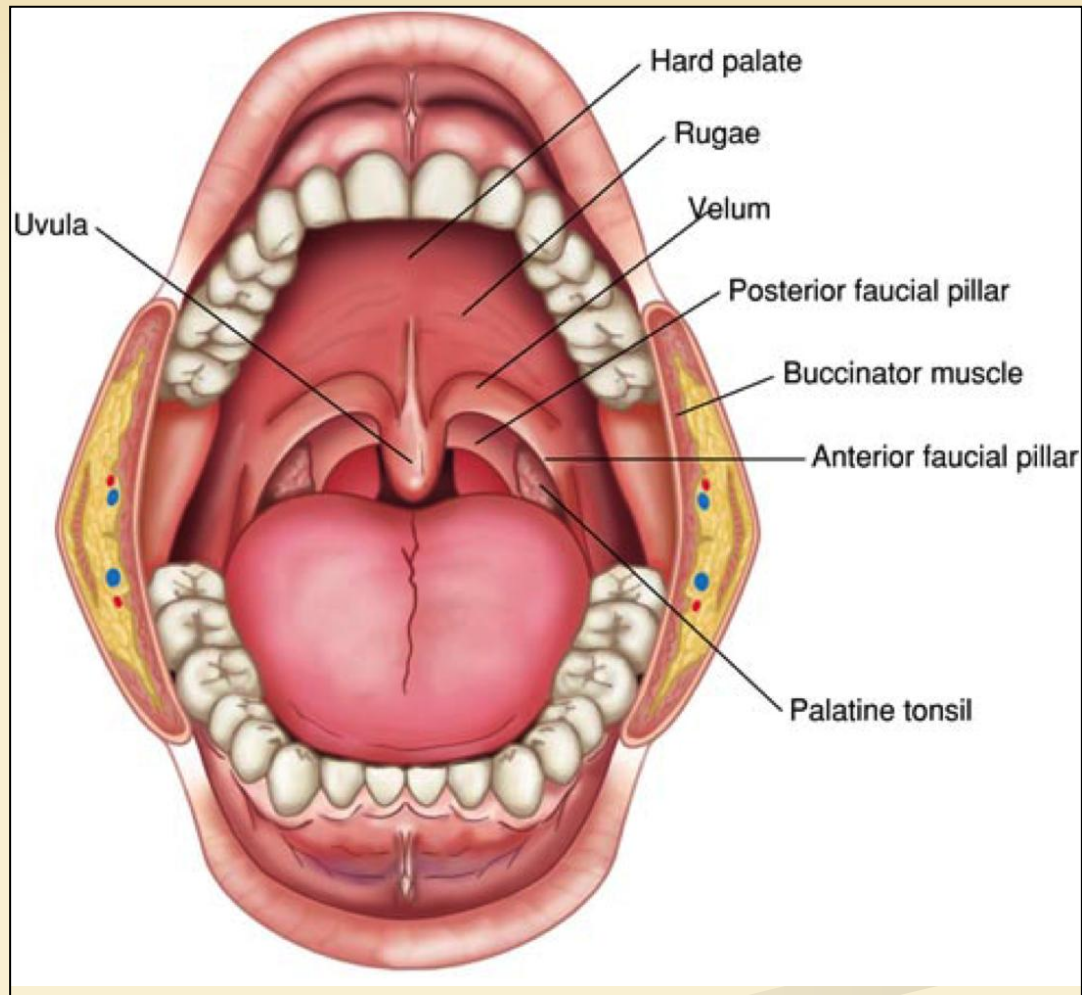

Is bounded superiorly by the soft palate, inferiorly by the root of the tongue and laterally by the palatoglossal and palatopharyngeal arches enclosing the tonsillary fossa and the palatine tonsil.

Waldeyer ring of lymphoid tissues



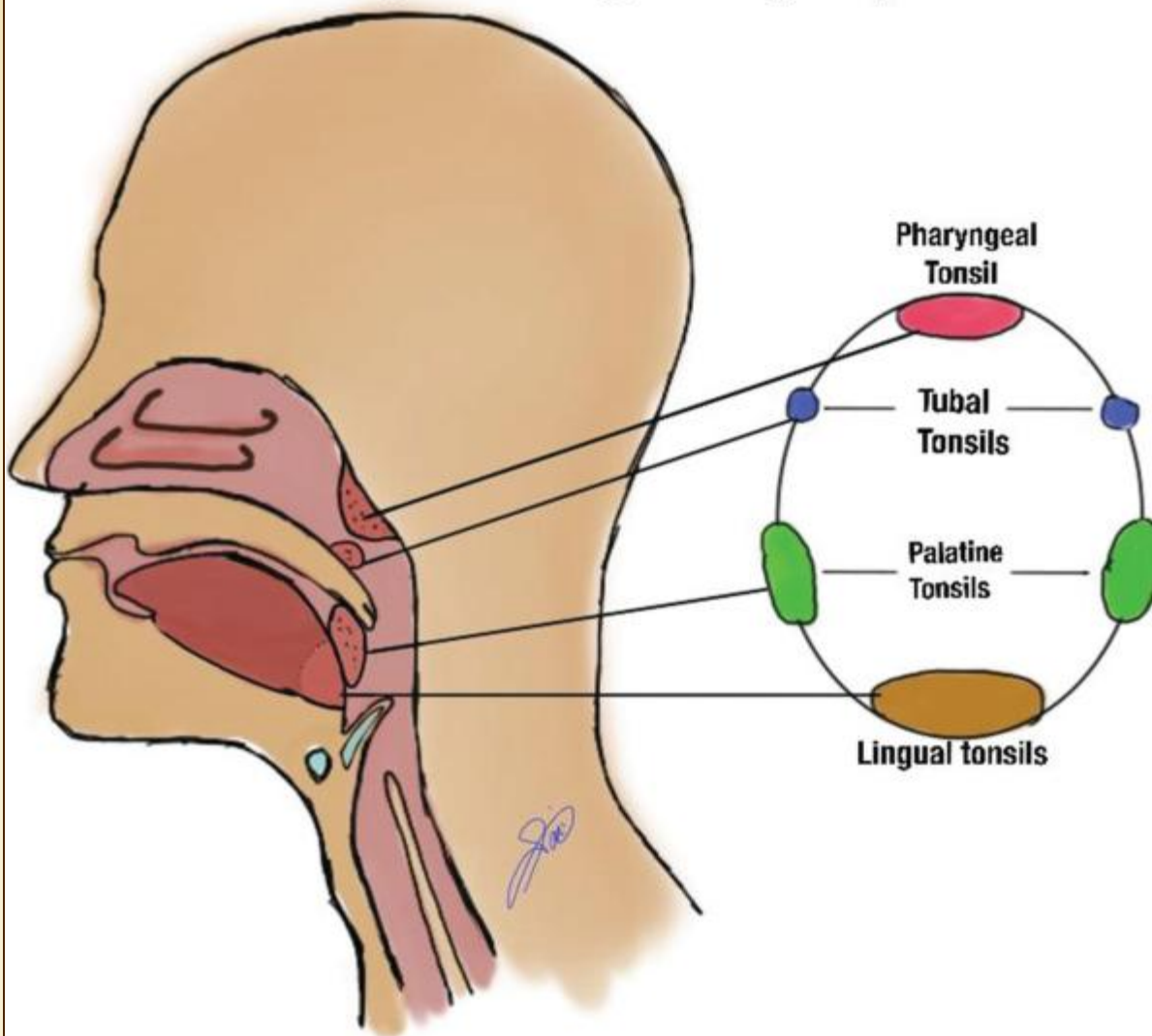

Blood supply of the (palatine) tonsils

